

Update No.12 - 2016 Dr Greg Miller

# Update on gastric carcinoma

Traditionally, gastric adenocarcinoma has been classified using histologic morphology according to either the Lauren or WHO classification systems (Table 1). However, there is little difference in clinical outcomes between these subgroups. In contrast, it is becoming increasingly apparent that there are distinct molecular subtypes of gastric cancer that might better predict survival and may have treatment implications.

Table 1. Histologic classification of gastric adenocarcinoma	
Lauren system	WHO system
Intestinal	Tubular
Diffuse	Papillary
	Mucinous
	Mixed
	Poorly cohesive

## Molecular classification of gastric adenocarcinoma

- **1. EBER positive** (2-20% of cases)
  - More common in males; body, fundus>antrum
  - Histology prominent lymphoid infiltrate surrounding the tumour cells
  - EBER-ISH positive
  - Extreme hypermethylation (CIMP-H); often show amplification/staining for PD-L1
  - May have improved survival

Fig. 1 Positive EBER –ISH in inset

# 2. Mismatch repair deficient (MSI-H) (8-25%)

- More common in older females
- Larger tumours; antral
- Histology intestinal phenotype
- Loss of MLH1
- Lower frequency of lymph node metastasis
- May have improved survival

Fig 2. Loss of MLH-1 staining in inset

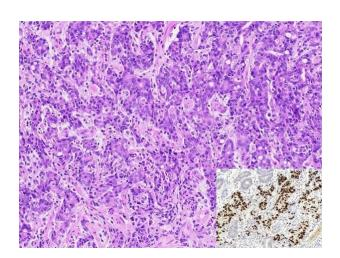

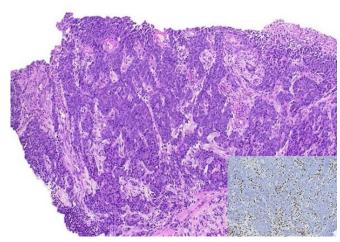

#### 3. Chromosomal instability (CIN) (50%)

- Most common subtype in adenocarcinomas of the GOJ
- Histology intestinal phenotype
- P53 overexpression
- Includes most HER-2 amplified cases

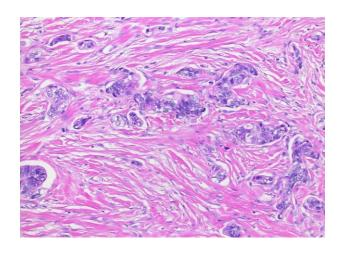

#### 4. **Genomically stable** (15-20% of cases)

- Younger age at diagnosis (median 59 years)
- Histology diffuse/poorly cohesive type
- Aberrant e-cadherin staining

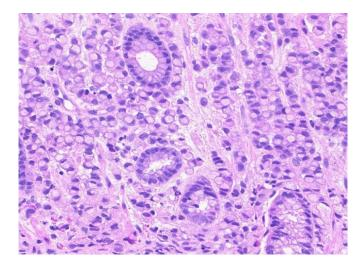

### **HER-2** and gastric cancer

- Her-2 is overexpressed in 7-34% of gastric/gastro-oesophageal junction adenocarcinomas
- Patient with locally advanced or metastatic gastric adenocarcinomas with overexpression of Her-2 by immunohistochemistry or in-situ hybridization (ISH) are eligible to receive trastuzumab (Herceptin)
- Her-2 positive tumours are usually of intestinal type; chromosomal instability with molecular profiling

#### **Hereditary gastric cancers**

- Familial diffuse gastric cancer
  - Autosomal dominant germline mutation in e-cadherin (CDH-1) gene
  - 1-3% of gastric cancers
  - Can occur in individuals as young as 14
  - Present with numerous foci of invasive signet ring cell (diffuse/poorly cohesive) type carcinoma
  - Prophylactic gastrectomy may be indicated in known carriers prior to the development of advanced gastric carcinoma
- Gastric adenocarcinoma and proximal polyposis syndrome (GAPPS)
  - Mutation in the promoter region of APC gene
  - Numerous fundic gland polyps in the gastric body with sparing of the lesser curve and antrum
  - Increased risk of developing gastric cancer

#### **Further reading**

Setia N et al. A protein and mRNA expression-based classification of gastric cancer. Mod Pathol. Epub 2016 April 1. Cancer Genome Atlas Research Network. Comprehensive molecular characterization of gastric adenocarcinoma. Nature. 2014; 513:202-9